Anatomy of the Elbow



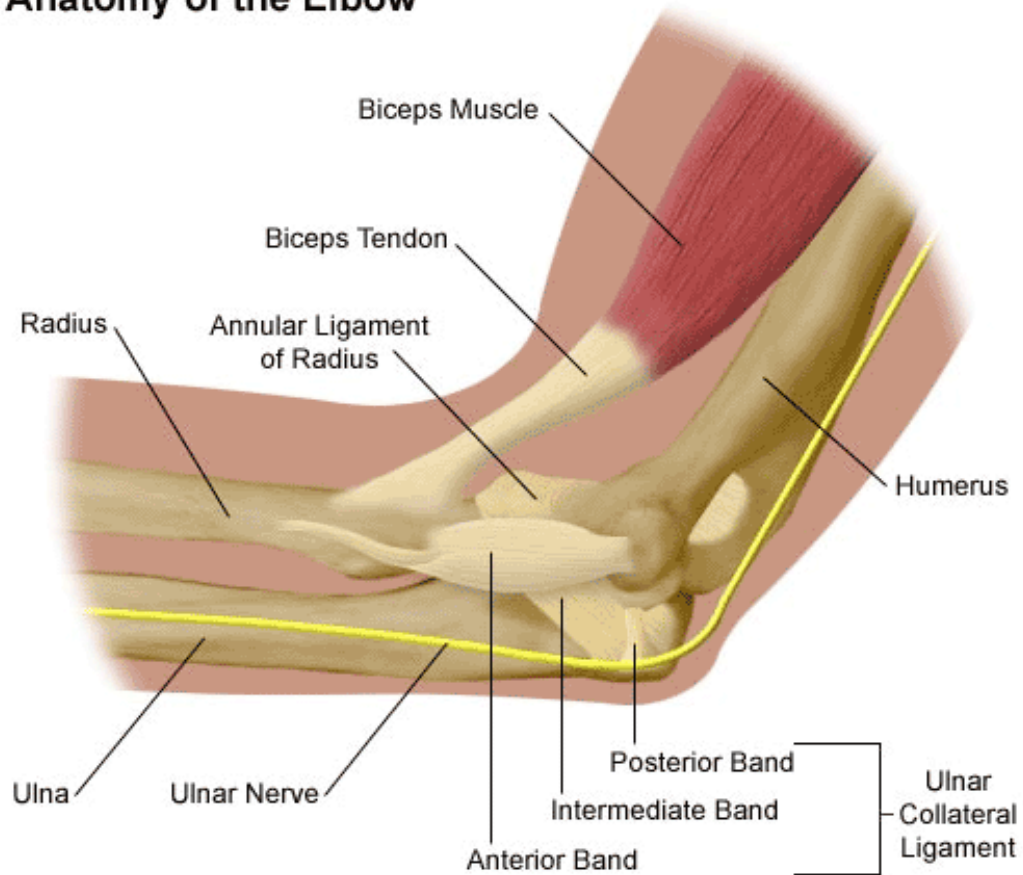

- - Medial & Lateral Epicondyles
- - Radiocapitellar Joint
- - Olecranon Bursa